

THE EAR









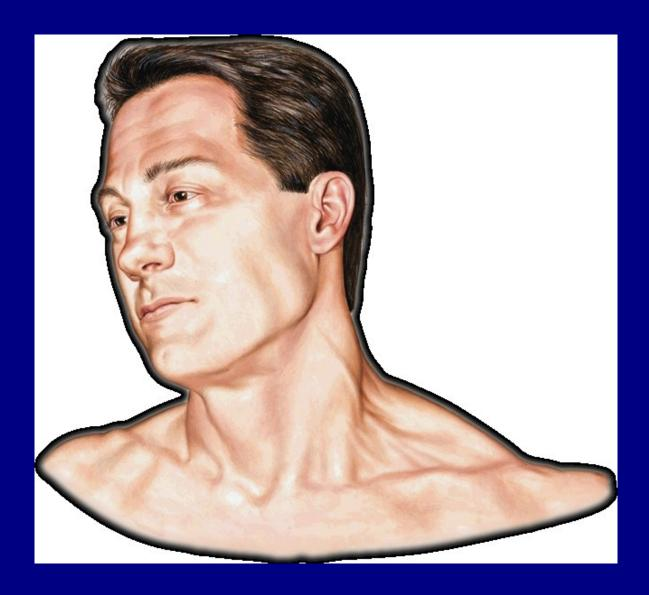

Head and neck

Human ear consists of:

- external ear
- middle ear
- internal ear

External ear



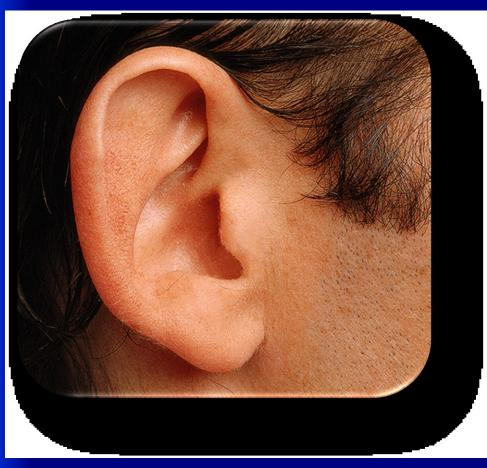

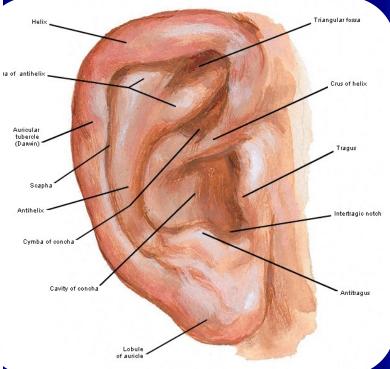

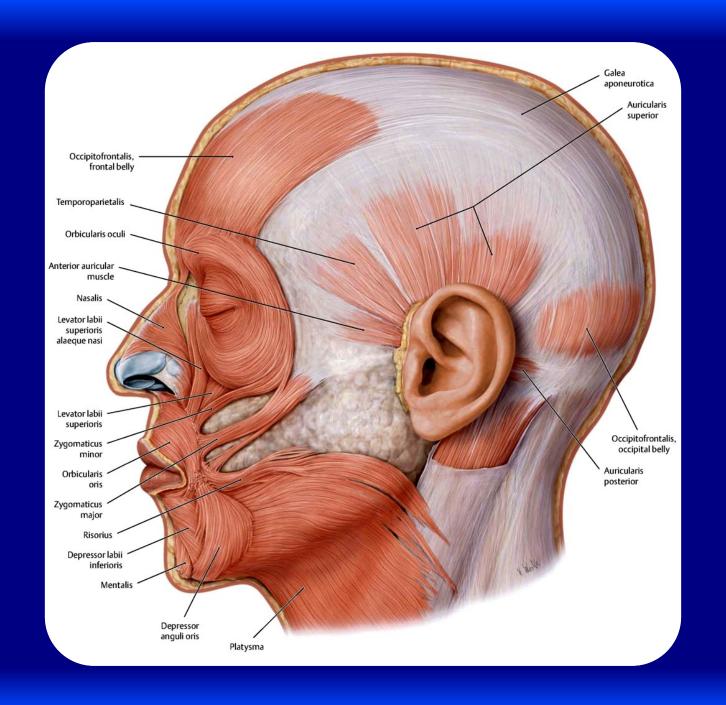

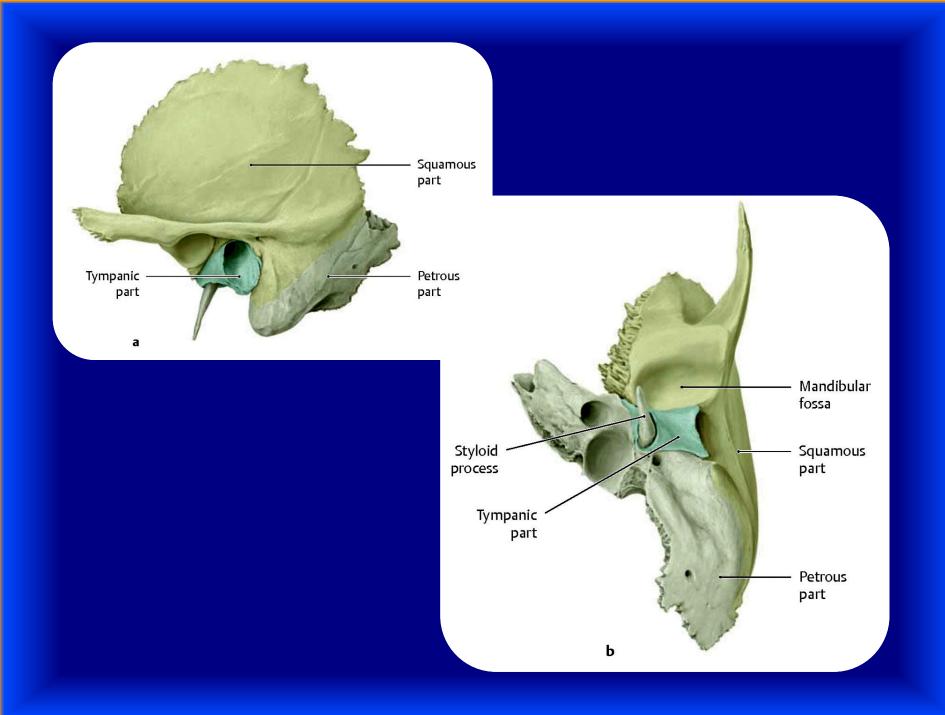

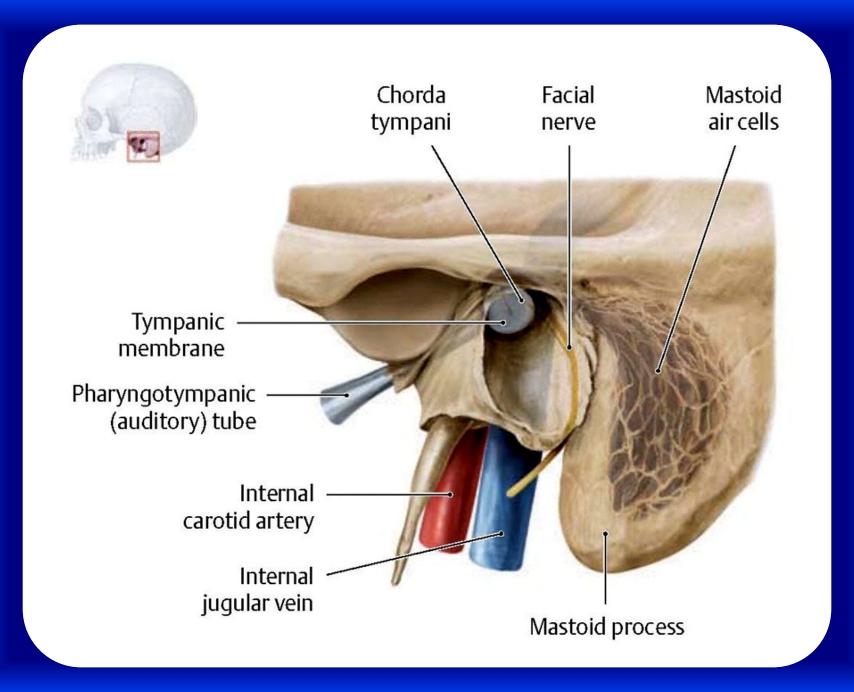

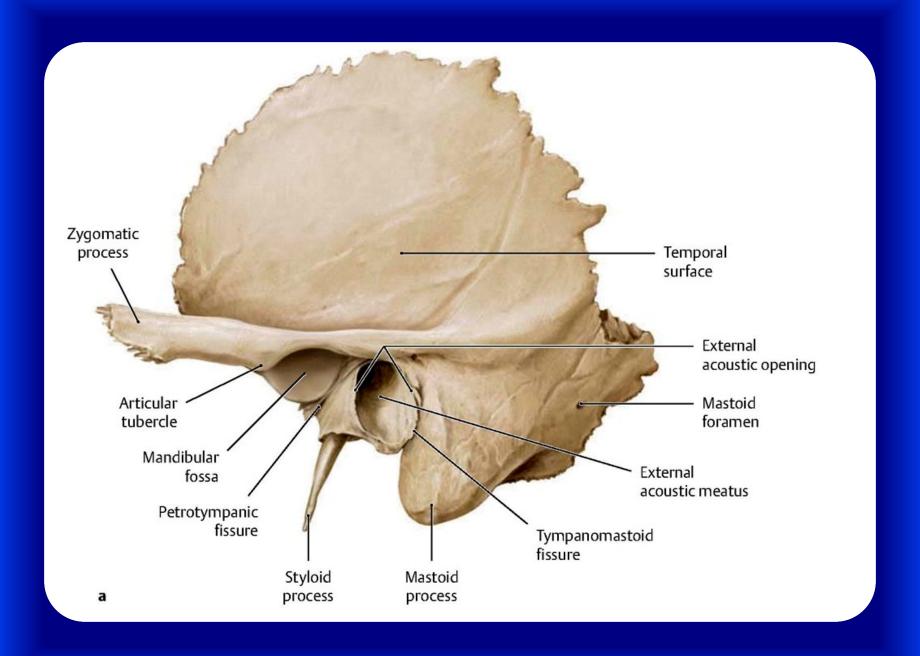

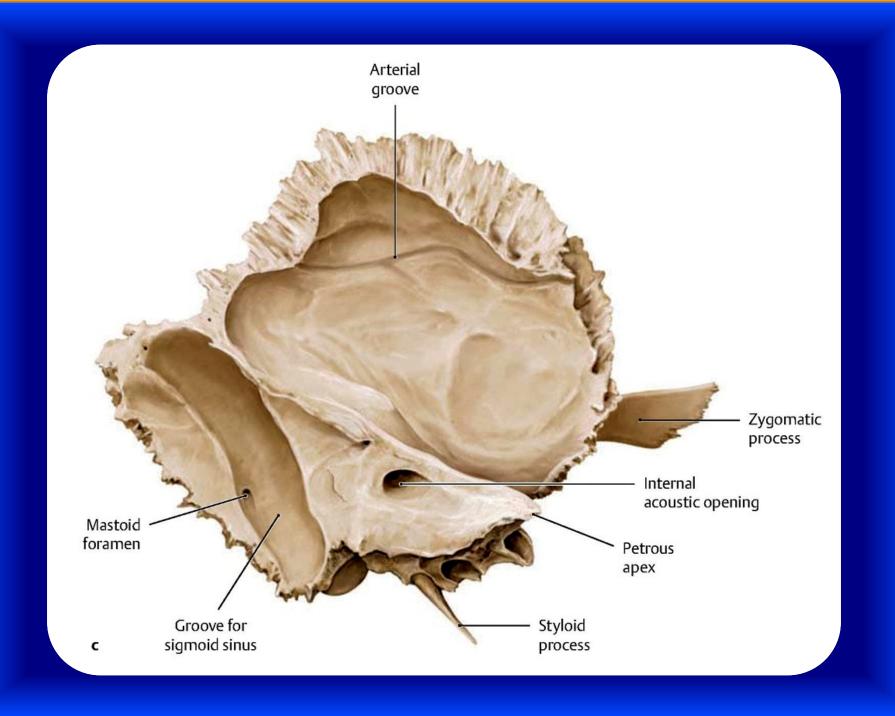

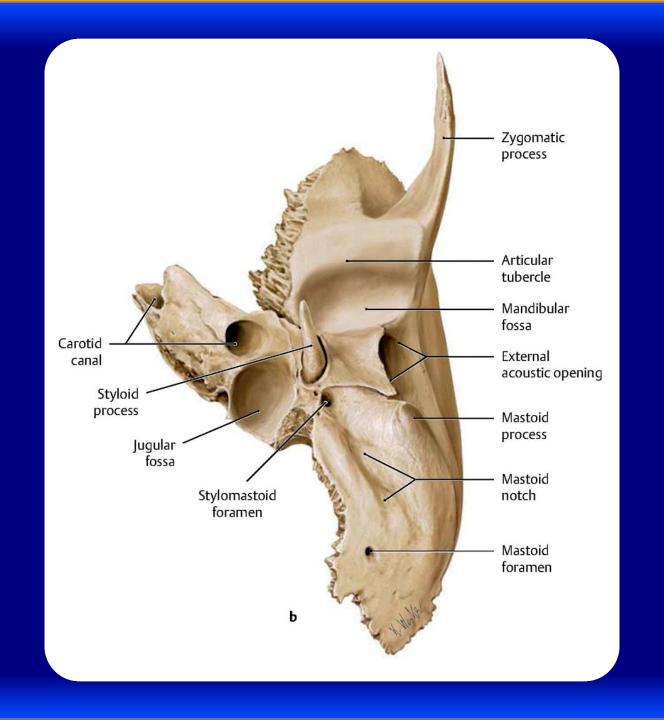

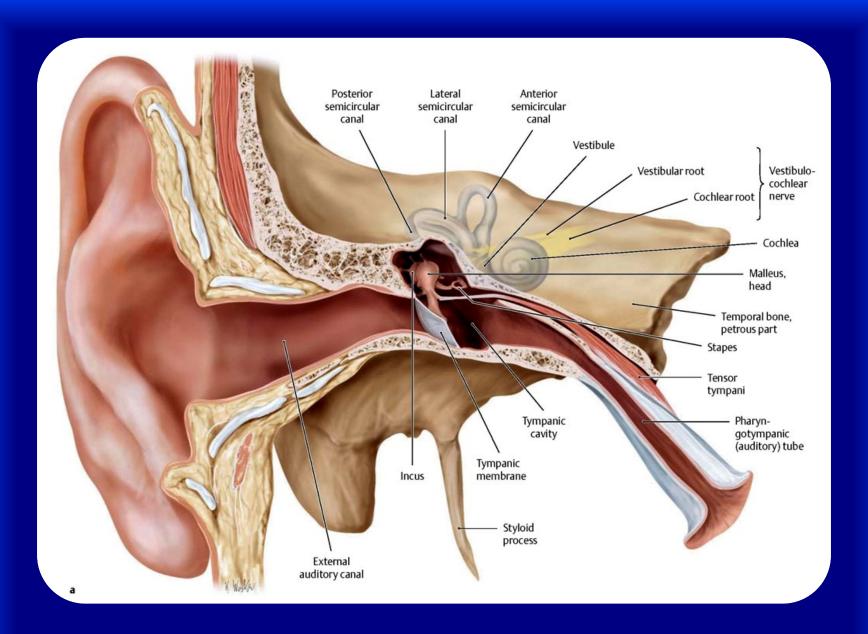

Auditory and vestibular apparatus in situ

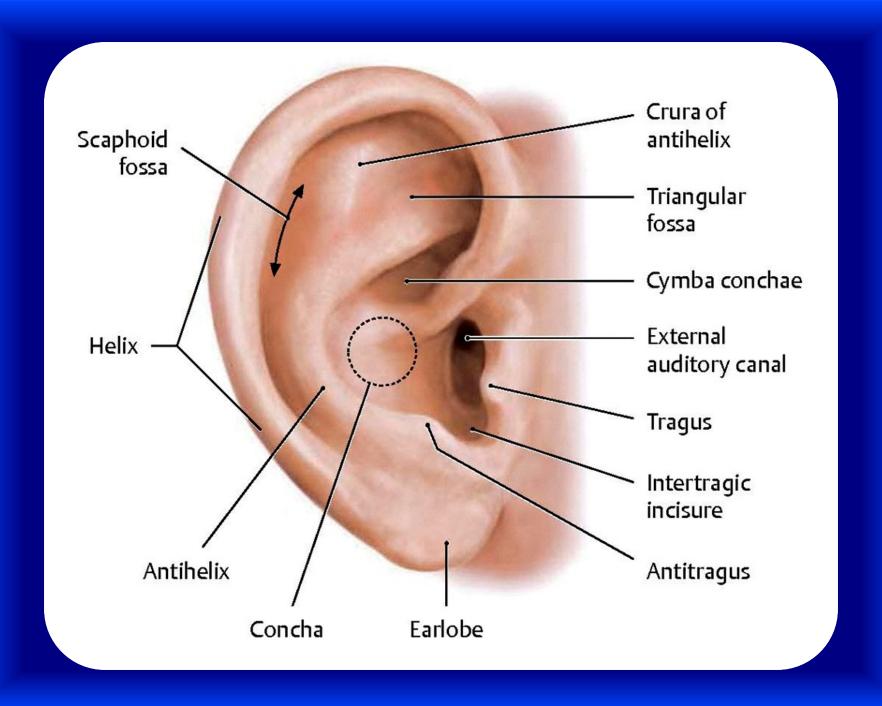

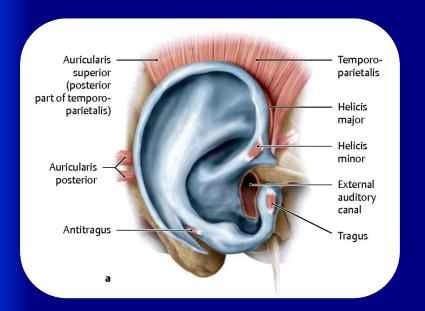

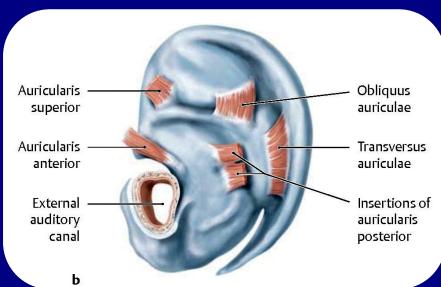

Cartilage and muscles of the auricle

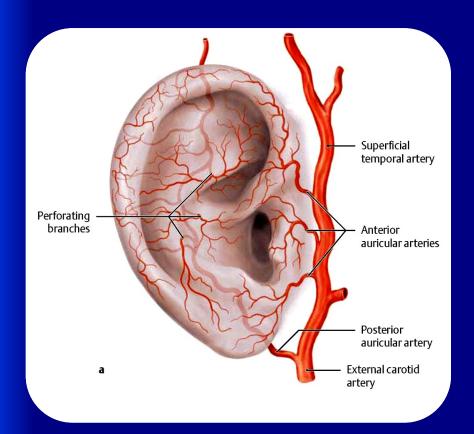

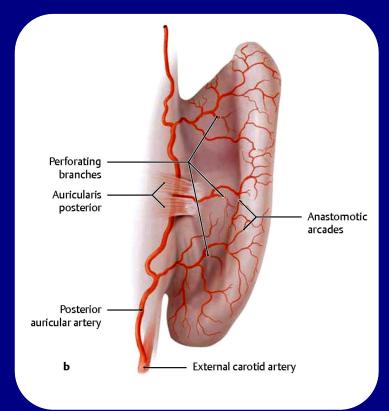

Arterial supply of the right auricle

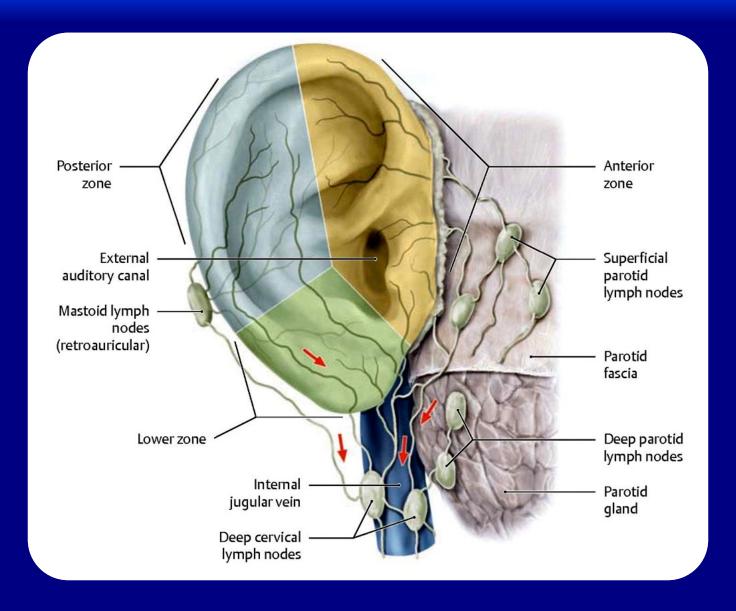

Auricle and external auditory canal: lymphatic drainage and regional groups of lymph nodes

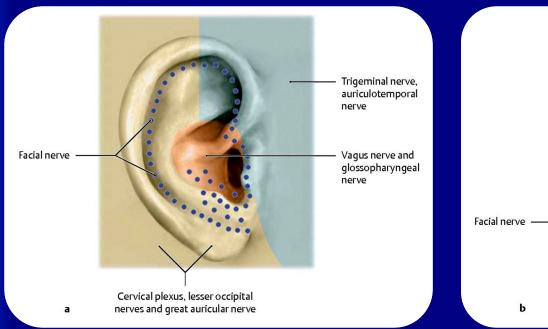

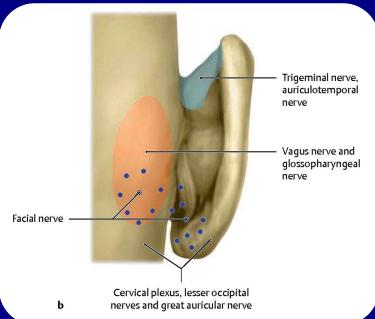

Sensory innervation of the auricle

Middle ear consists of:

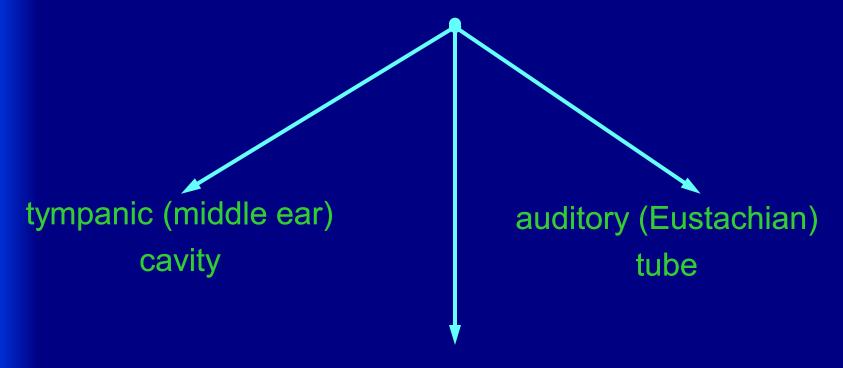

mastoid air cells with mastoid antrum

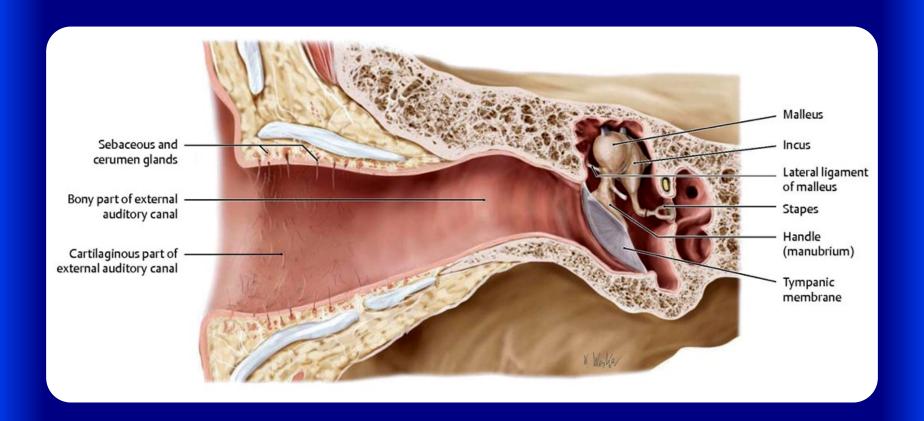

External auditory canal, tympanic membrane, and tympanic cavity

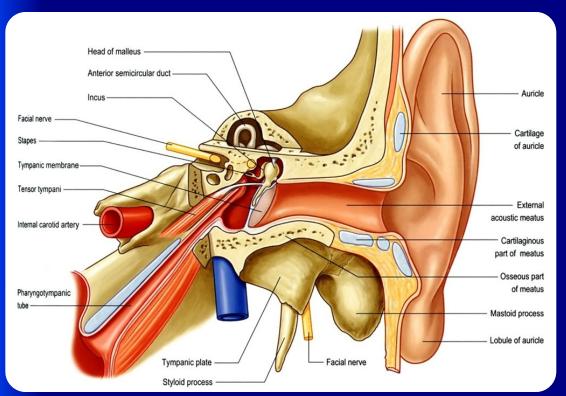

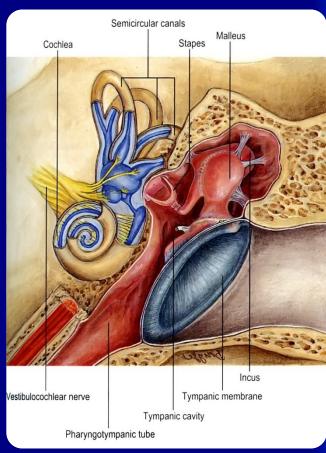

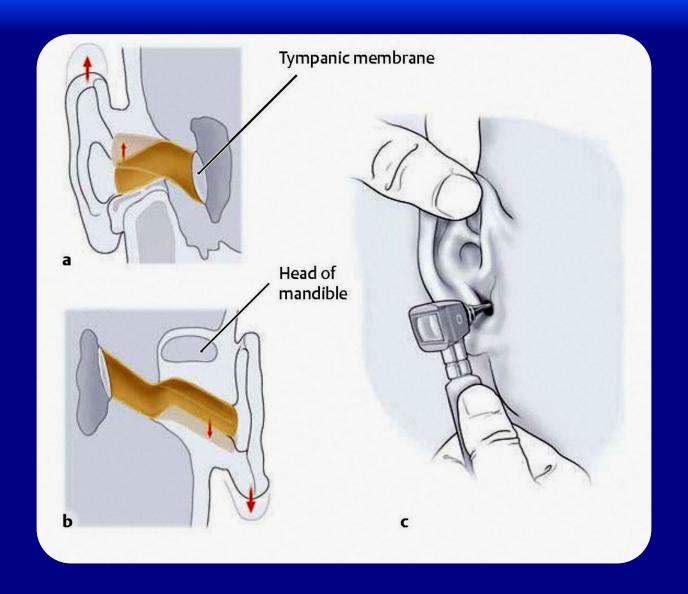

Curvature of the external auditory canal

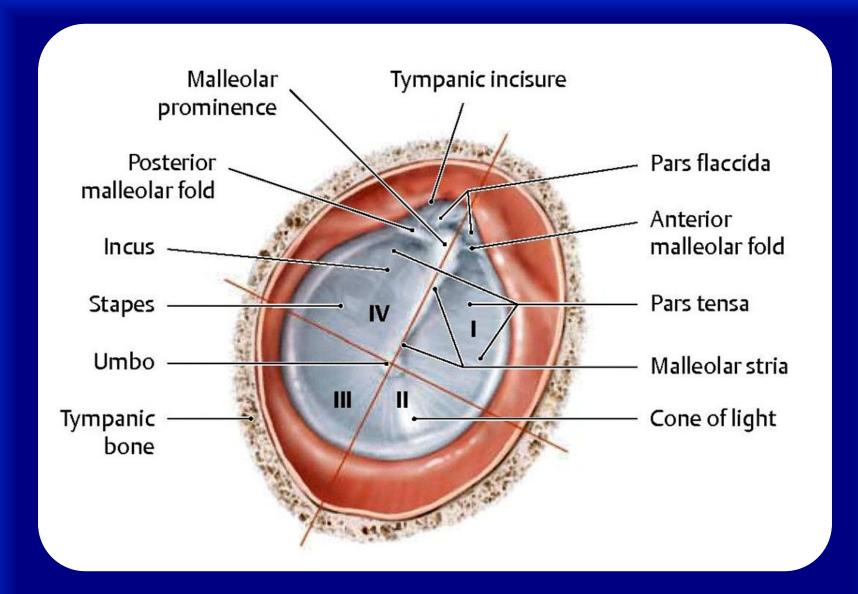

Tympanic membrane

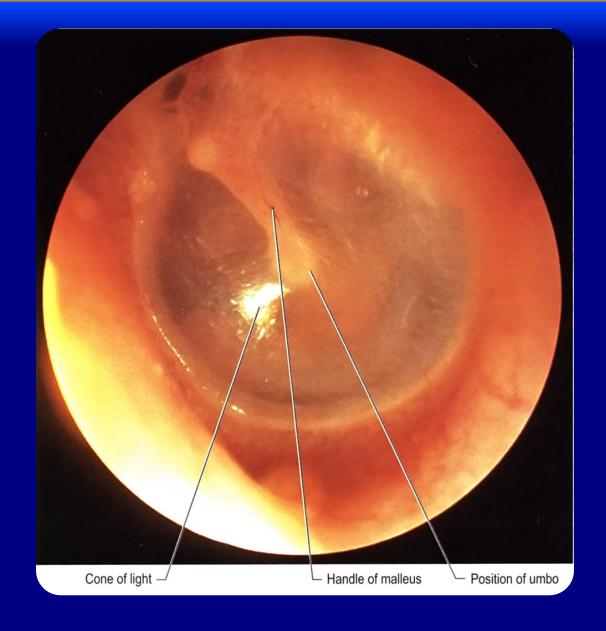

Auroscopic view of left tympanic membrane. Note that a bright cone of light is seen in the anteroinferior quadrant of the membrane when it is illuminated.

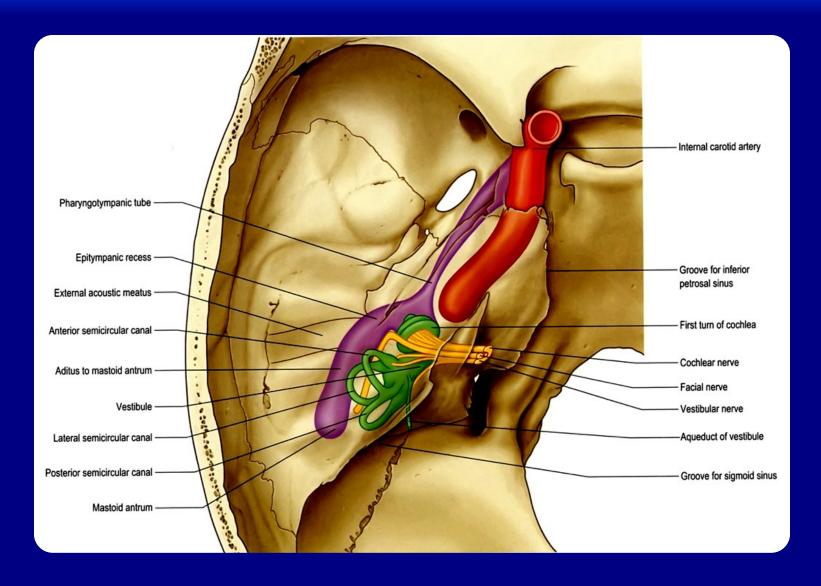

The left auditory apparatus as if viewed through a semi-transparent temporal bone.

Note the genu in the facial nerve at the site of the geniculate ganglion.

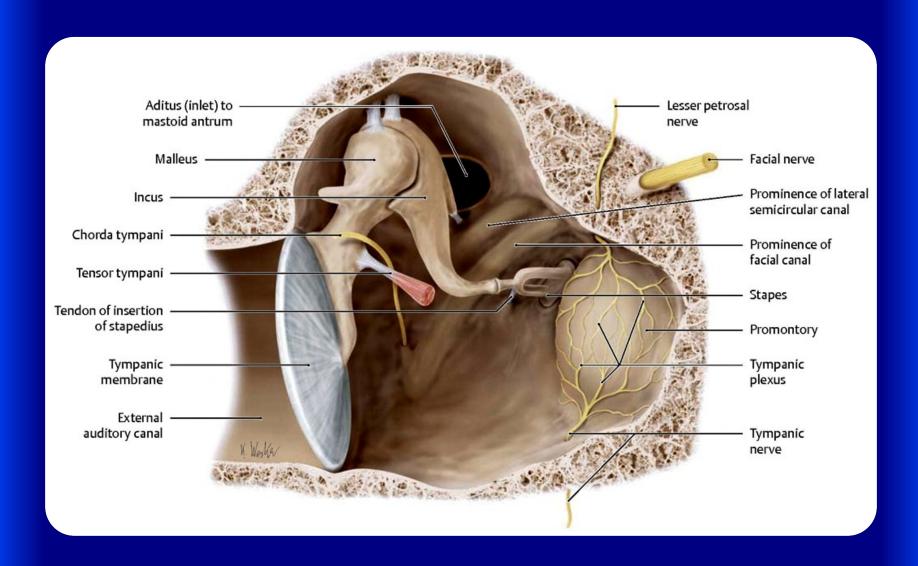

Walls of the tympanic cavity

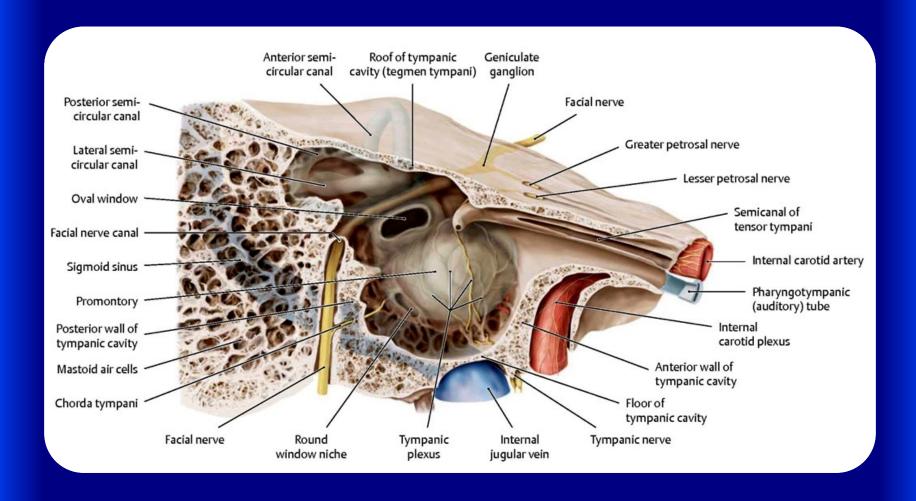

Tympanic cavity: clinically important anatomical relationships

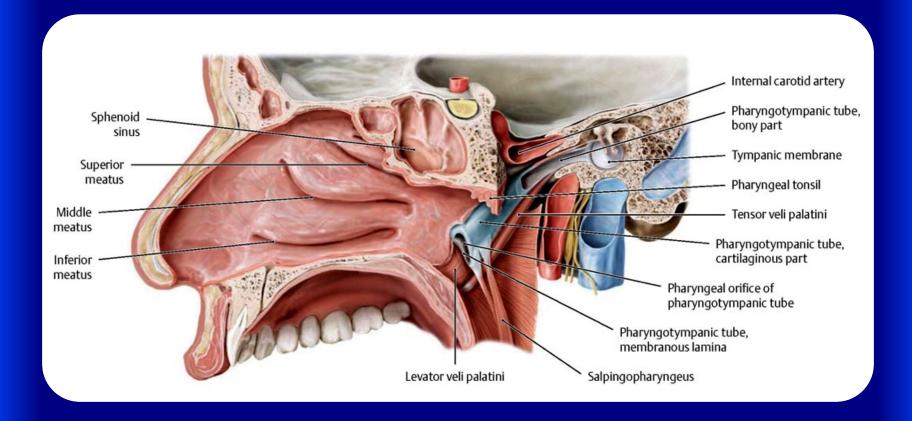

Pharyngotympanic (auditory) tube

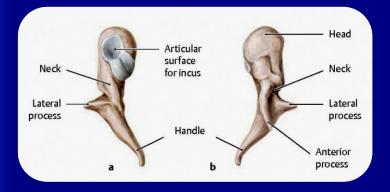

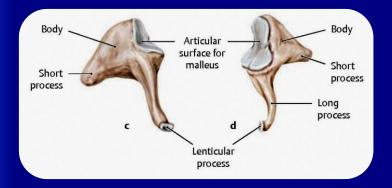

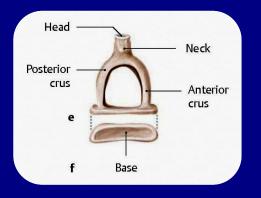

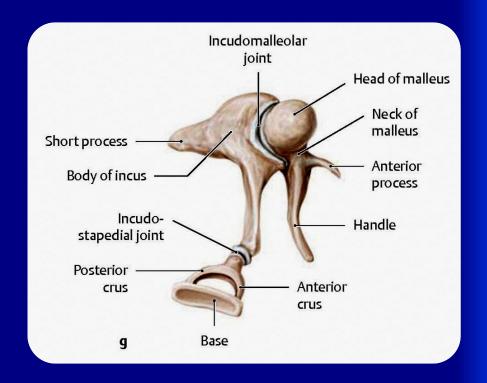

Auditory ossicles

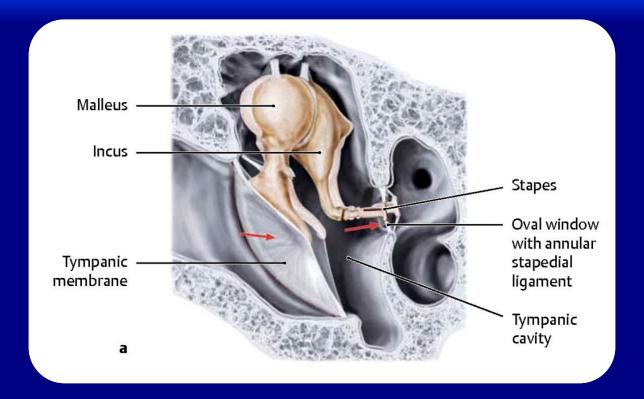

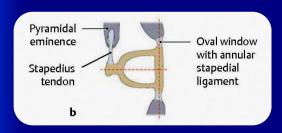

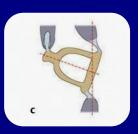

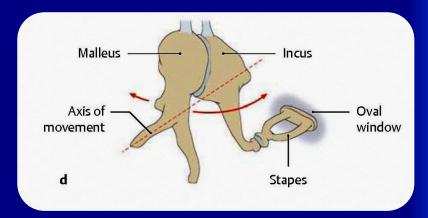

Function of the ossicular chain

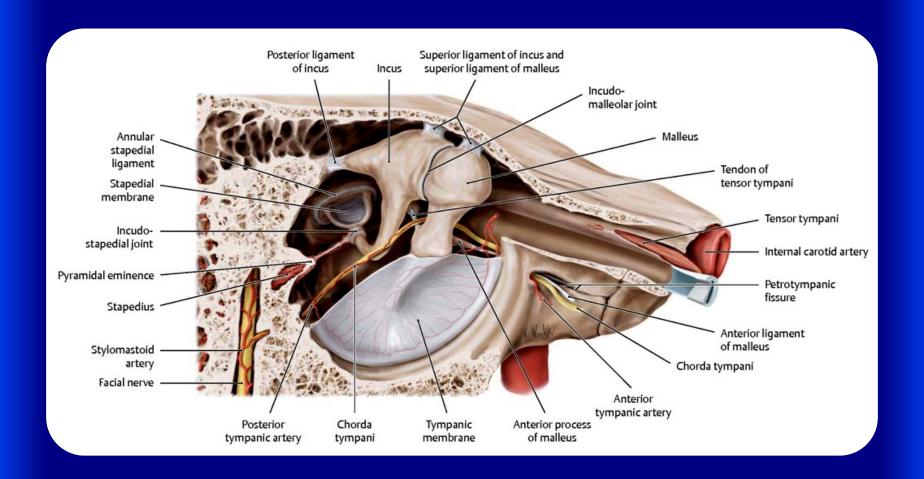

Ossicular chain in the tympanic cavity

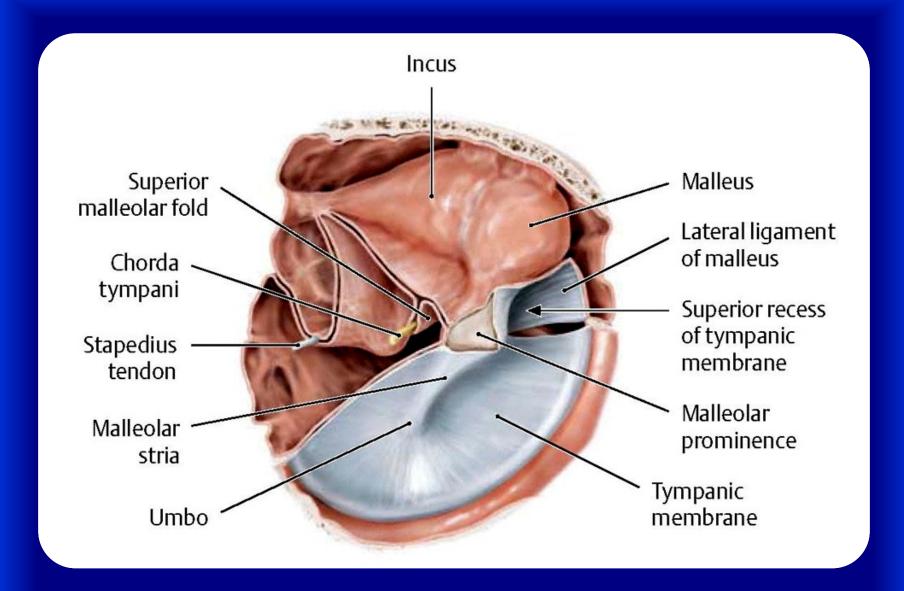

Mucosal lining of the tympanic cavity

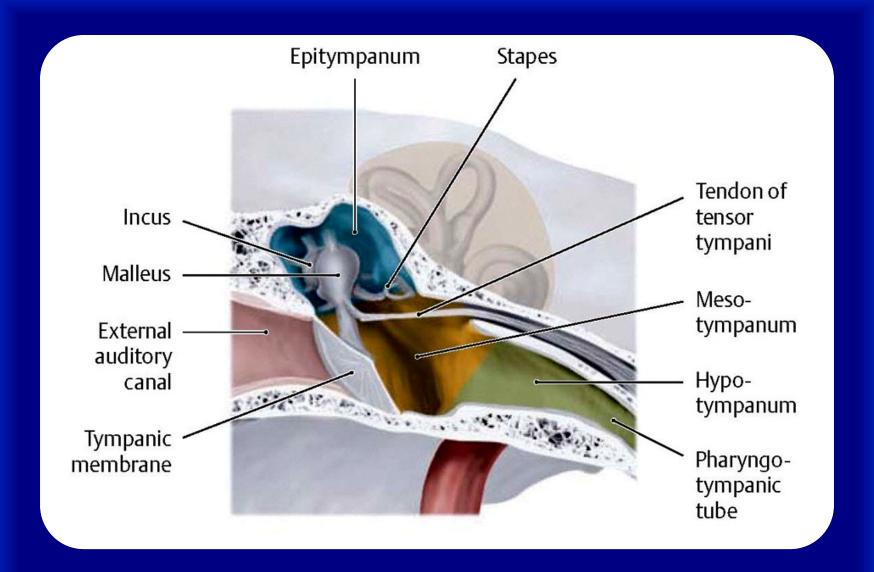

Clinically important levels of the tympanic cavity

Internal (inner) ear consists of:

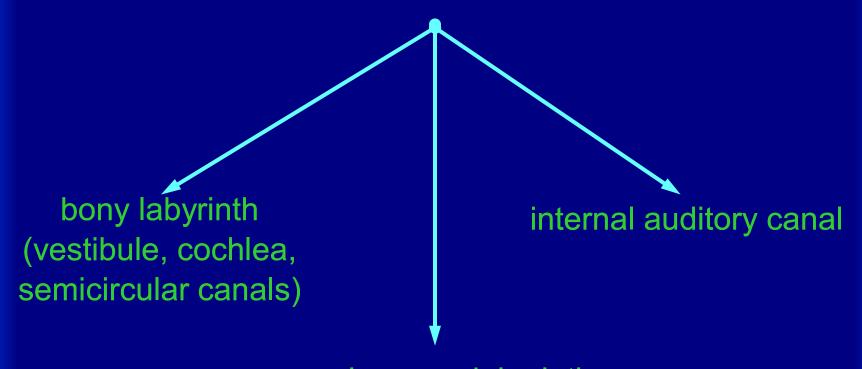

membranous labyrinth (utricule, saccule, cochlear duct, semicircular ducts)

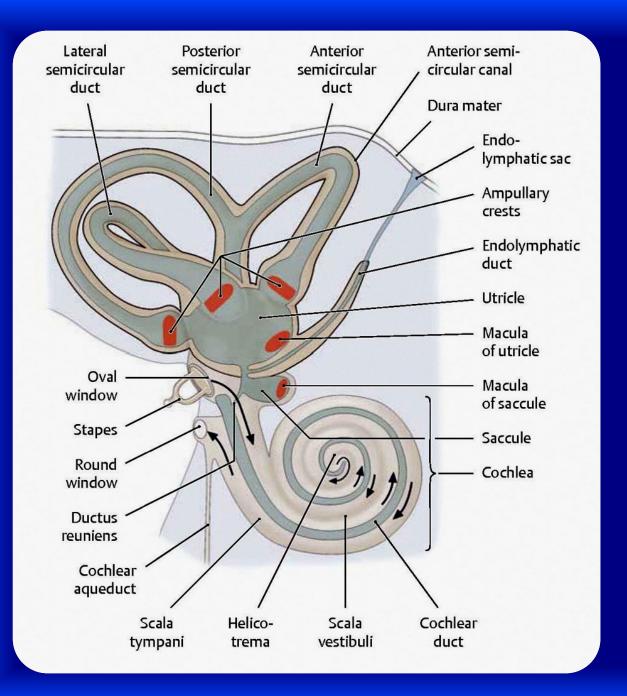

Schematic diagram of the inner ear

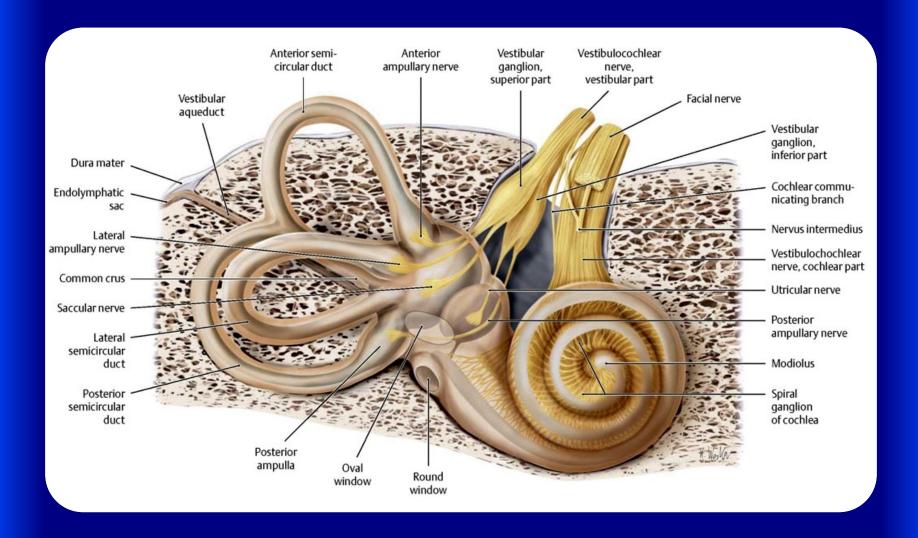

Clinically important levels of the tympanic cavity

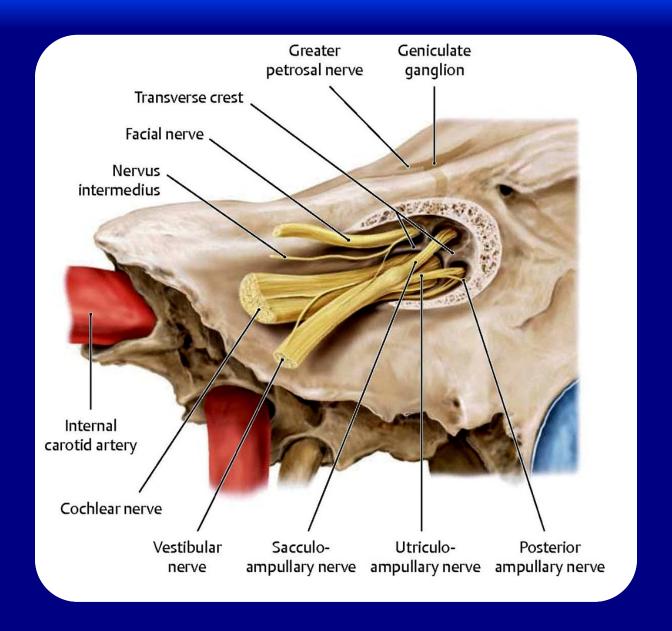

Passage of cranial nerves through the right internal acoustic meatus

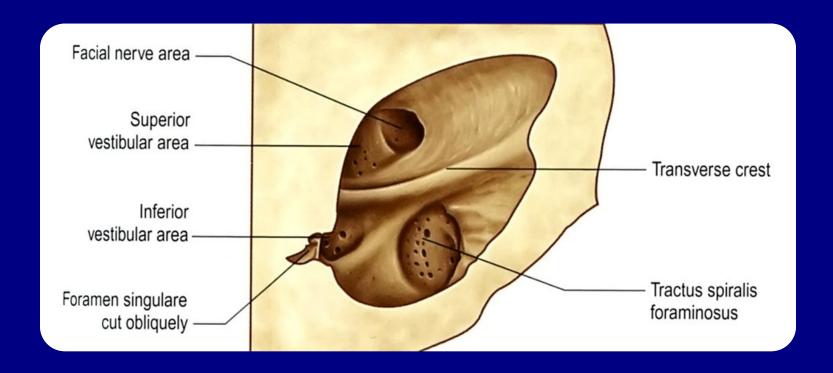

The fundus of the left internal acoustic meatus, exposed by a section through the petrous part of the left temporal bone nearly parallel to the line of its superior border.

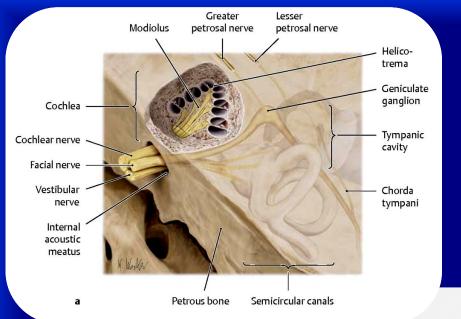

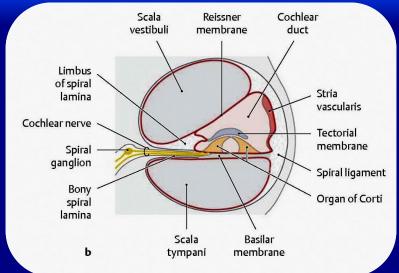

Location and structure of the cochlea

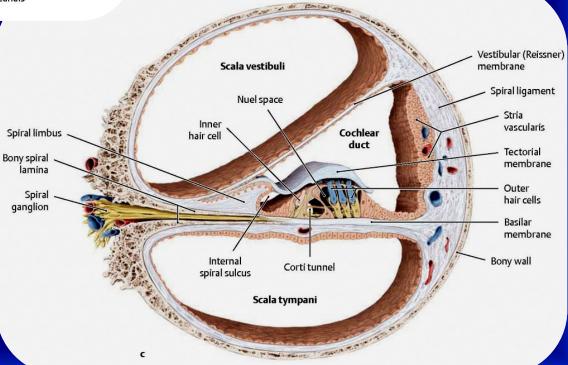

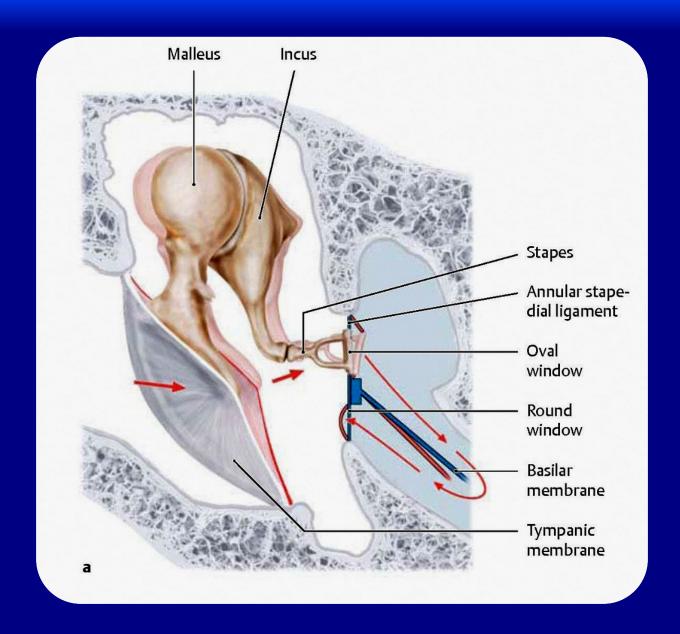

Sound conduction during hearing

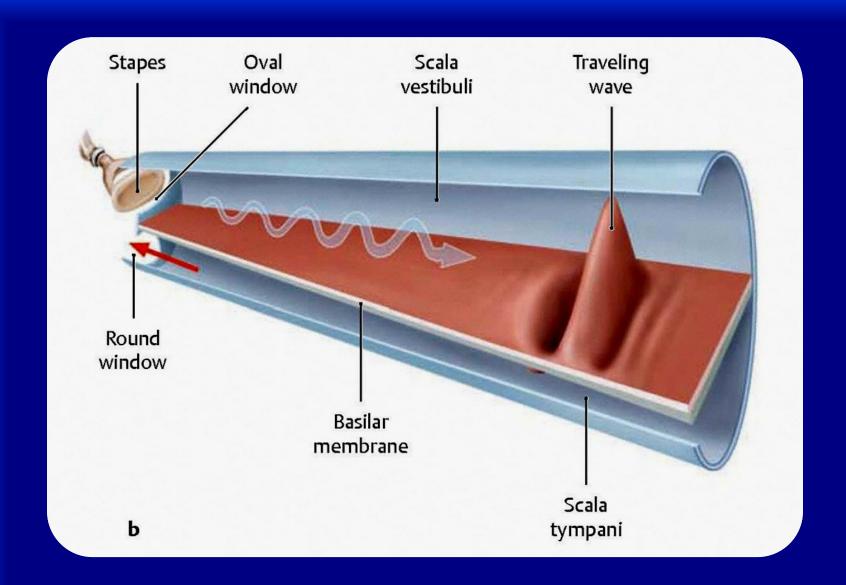

Sound conduction during hearing

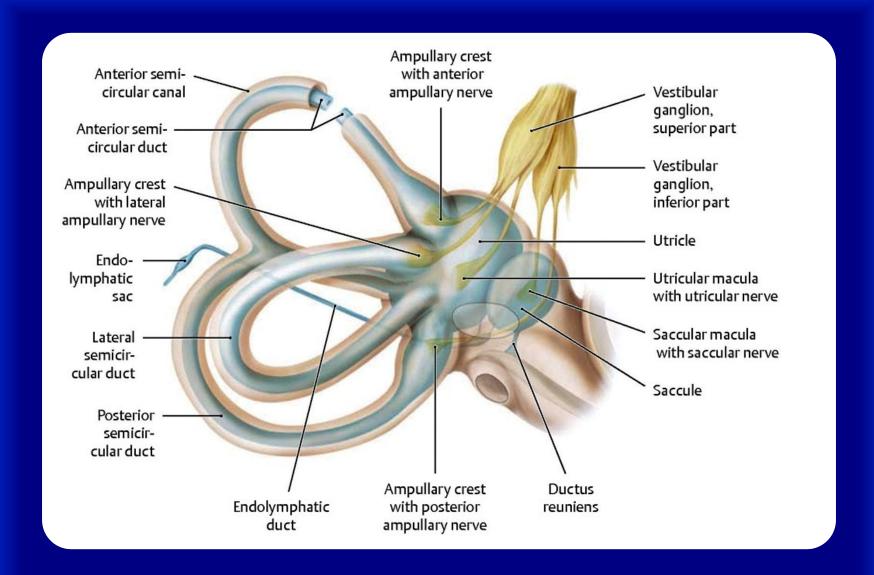

Structure of the vestibular apparatus

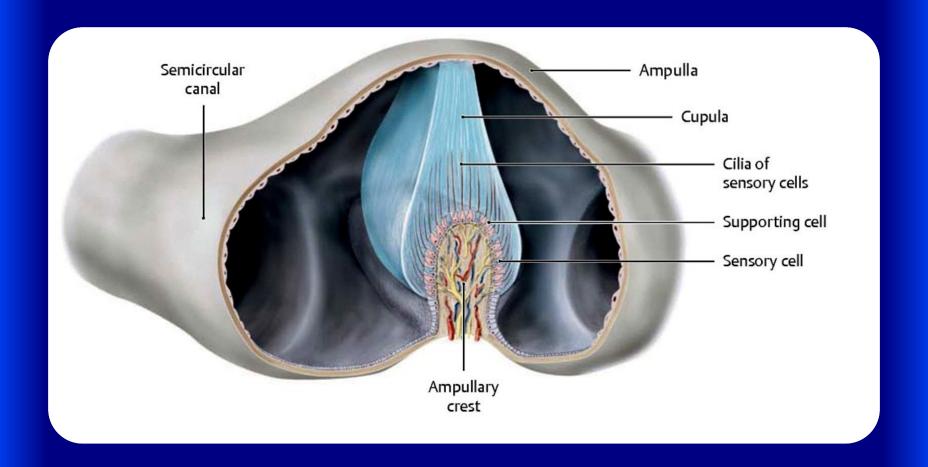

Structure of the ampulla and ampullary crest

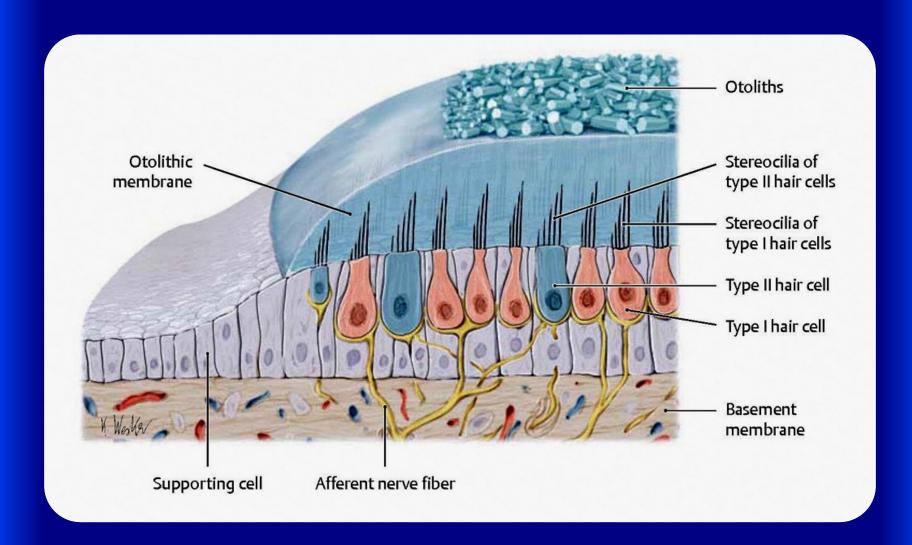

Structure of the utricular and saccular maculae

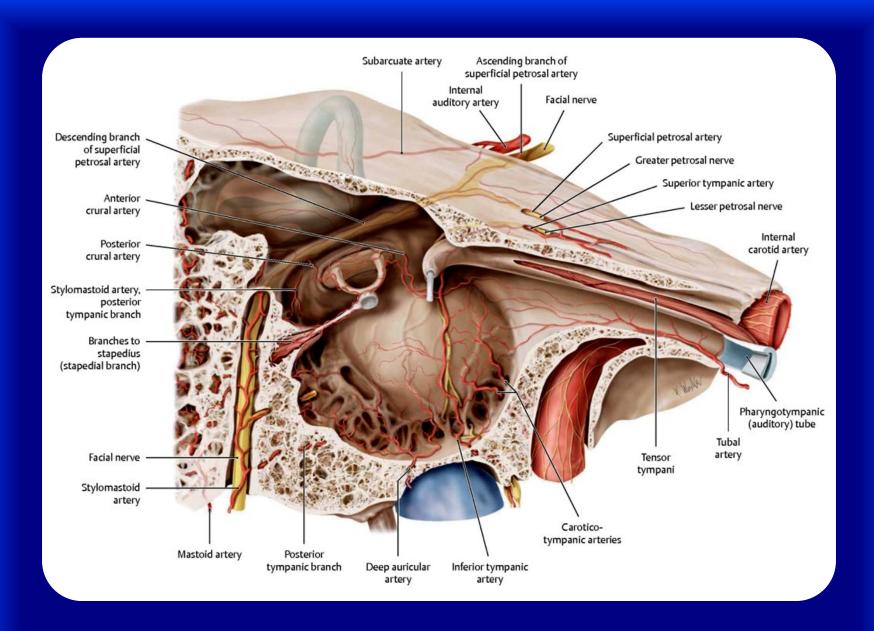

Arteries of the tympanic cavity and mastoid air cells

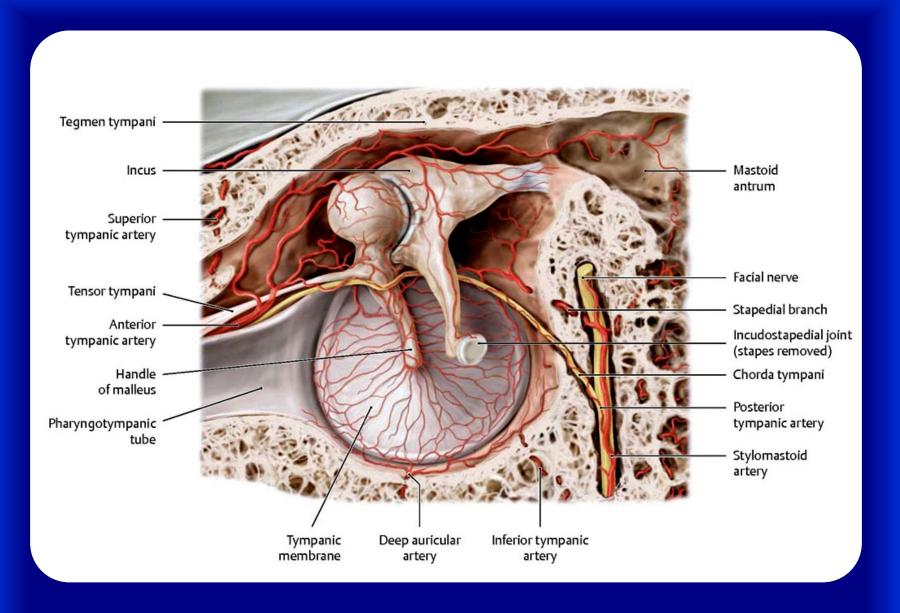

Vascular supply of the ossicular chain and tympanic membrane

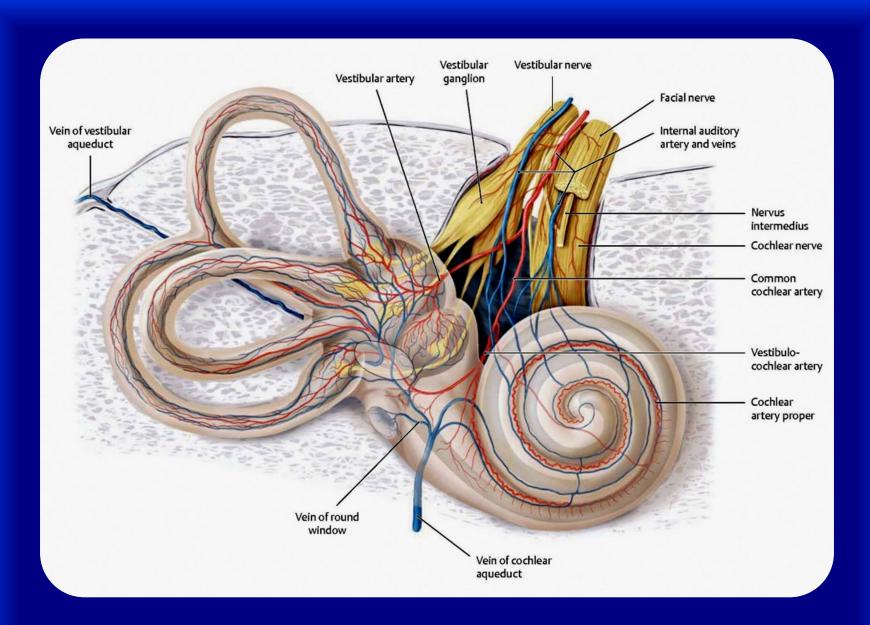

Blood supply of the labyrinth